



Equine Veterinarians Australia

A Special Interest Group of the Australian Veterinary Association Ltd. ABN 63 008 522 852



VETERINARY REPORT ON BROODMARE FOR SALE

This examination is limited to an assessment of the reproductive matters below and should in no way be relied upon as a representation or expression of opinion as to breeding soundness. It is beyond the scope of this examination to definitively detect if this mare has been treated with EquiVacc® Vaccine or any other medication.

Animal presented as: AMELIA'S JEWEL (AUS)		Age/DOB: 2019
(If unnamed) Sire: _____		Dam: _____
Breed: THOROUGHBRED	Colour: Bay	Microchip No: 9851 0001 2167 504
Owner (if known): _____		Address (if known): _____
Person requesting examination: P. O'BRIEN		Place of examination: SEGENHOF STUD



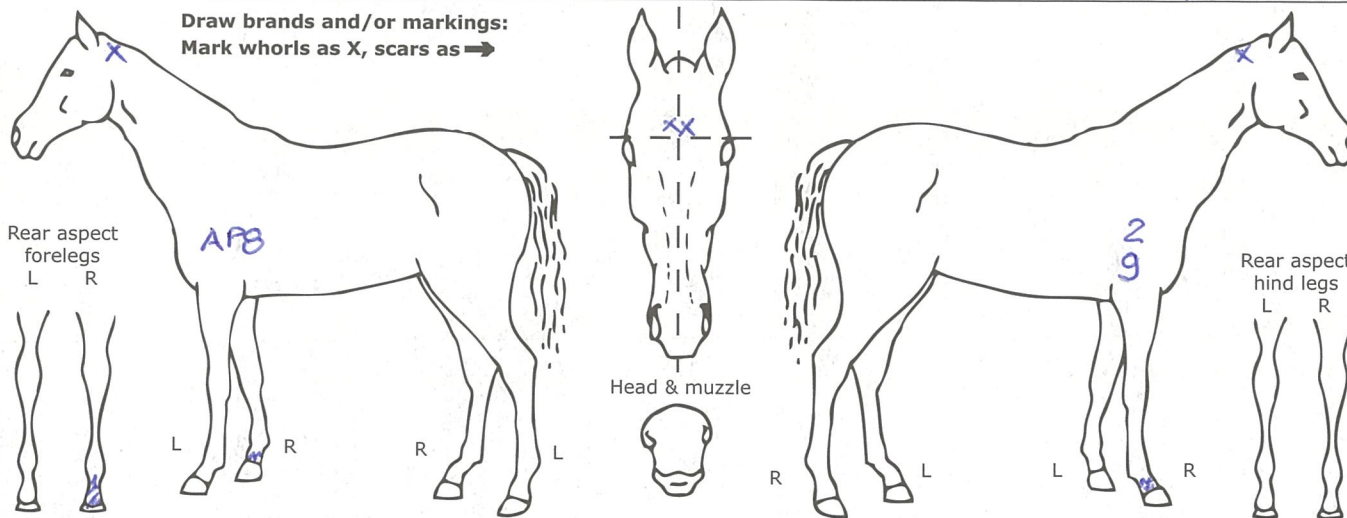

This mare was examined (please tick)

Under Sedation	<input checked="" type="checkbox"/>
Not Sedated	<input type="checkbox"/>
Other Physical Restraint	<input type="checkbox"/>

The mare was (please tick)

Pregnant	<input type="checkbox"/>
Not Pregnant	<input checked="" type="checkbox"/>

Reported last serve date

Vaccination Y/N Date

Hendra (HeV)	<input type="checkbox"/>	<input type="checkbox"/>
Tetanus	<input type="checkbox"/>	<input type="checkbox"/>
Strangles	<input type="checkbox"/>	<input type="checkbox"/>
EHV-1,4	<input type="checkbox"/>	<input type="checkbox"/>

Ovaries		NL	Ab	NE		NL	Ab	NE	Total Ovarian Dimensions	Largest Follicle Diameter	Comments:
Manual Examination per Rectum	Left	<input checked="" type="checkbox"/>	<input type="checkbox"/>	<input type="checkbox"/>	Right	<input checked="" type="checkbox"/>	<input type="checkbox"/>	<input type="checkbox"/>	L. 40x50x50mm	30mm	NAD
U/S Examination	Left	<input checked="" type="checkbox"/>	<input type="checkbox"/>	<input type="checkbox"/>	Right	<input checked="" type="checkbox"/>	<input type="checkbox"/>	<input type="checkbox"/>	R. 50x50x50mm	20mm	NAD

Uterus	NL	Ab	NE
Manual Examination per Rectum	<input checked="" type="checkbox"/>	<input type="checkbox"/>	<input type="checkbox"/>
U/S Examination	<input checked="" type="checkbox"/>	<input type="checkbox"/>	<input type="checkbox"/>
	Y	N	NE
Uterine Cysts?	<input type="checkbox"/>	<input checked="" type="checkbox"/>	<input type="checkbox"/>
Uterine Fluid?	<input type="checkbox"/>	<input checked="" type="checkbox"/>	<input type="checkbox"/>
Comments: OESTRUS OEDEMA 3/5			

Cervix	NL	Ab	NE
Manual Examination per Vagina	<input checked="" type="checkbox"/>	<input type="checkbox"/>	<input type="checkbox"/>
U/S Examination	<input checked="" type="checkbox"/>	<input type="checkbox"/>	<input type="checkbox"/>
Visual Examination per Speculum	<input type="checkbox"/>	<input type="checkbox"/>	<input checked="" type="checkbox"/>
Comments: NAD			

Vulva	Y	N	NE
Caslicked / repairs?	<input type="checkbox"/>	<input checked="" type="checkbox"/>	<input type="checkbox"/>
Comments: NAD			

Vagina	NL	Ab	NE
Manual Examination per Vagina	<input checked="" type="checkbox"/>	<input type="checkbox"/>	<input type="checkbox"/>
U/S Examination	<input checked="" type="checkbox"/>	<input type="checkbox"/>	<input type="checkbox"/>
Visual Examination per Speculum	<input type="checkbox"/>	<input type="checkbox"/>	<input checked="" type="checkbox"/>
Comments: NAD			

Udder	NL	Ab	NE
Visual Examination	<input checked="" type="checkbox"/>	<input type="checkbox"/>	<input type="checkbox"/>
Manual Examination	<input type="checkbox"/>	<input type="checkbox"/>	<input checked="" type="checkbox"/>
Comments: NAD.			

Other comments: **NAD = No Abnormality Detected**

Date: 28.04.25.	Signed:
Name (please print): CAMERON COLLINS	Place stamp/write address here:
Contact Number: 02 65457333	Scone Equine Hospital
AVA No: 6517	106 Liverpool St
VPB No: N5615.	Scone NSW 2337

24450