This examination is limited to an assessment of the reproductive matters below and should in no way be relied upon as a representation or expression of opinion as to breeding soundness. It is beyond the scope of this examination to definitively detect if this mare has been treated with EquiVacc or any other medication.

Animal presented as: AMOUR S I R R A		Age/DOB: 6.10.20
(If unnamed) Sire:		Dam:
Breed: TB	Colour:	Microchip No: 985/0001218023/
Owner (if known):		Address (if known):
Person requesting examination: OWNER		Place of examination: LIME COUNTRY



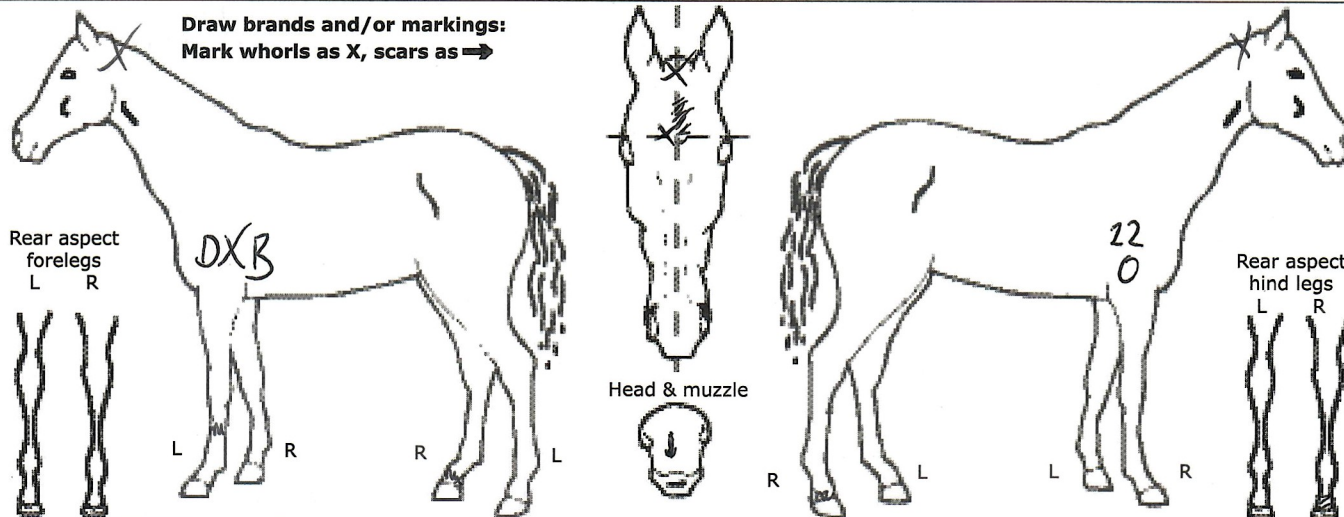

This mare was examined (please tick)

Under Sedation	☒
Not Sedated	☐
Other Physical Restraint	☐

The mare was (please tick)

Pregnant	☐
Not Pregnant	☒

Reported last serve date

--

Vaccination Y/N Date

Hendra (HeV)		
Tetanus		
Strangles		
EHV-1,4		

Ovaries		NL	Ab	NE		NL	Ab	NE	Total Ovarian Dimensions	Largest Follicle Diameter	Comments:
Manual Examination per Rectum	Left	☒			Right	☒			L: 6.0 x 4.4cm	3.2cm	
U/S Examination	Left	☒			Right	☒			R: 4.5 x 3.3cm	2.0-5cm	

Uterus	NL	Ab	NE
Manual Examination per Rectum	☒		
U/S Examination	☒		
	Y	N	NE
Uterine Cysts?		☒	
Uterine Fluid?		☒	
Comments:			

Cervix	NL	Ab	NE
Manual Examination per Vagina	☒		
U/S Examination	☒		
Visual Examination per Speculum			☒
Comments:			

Vulva	Y	N	NE
Caslicked / repairs?		☒	
Comments:			

Vagina	NL	Ab	NE
Manual Examination per Vagina	☒		
U/S Examination			☒
Visual Examination per Speculum			☒
Comments:			

Udder	NL	Ab	NE
Visual Examination	☒		
Manual Examination			☒
Comments:			

Other comments: **No ovarian cyclicity at this time**

Date: 1.5.2025	Signed: 

Name (please print): AARON HODDER	Place stamp/write address here:
Contact Number: (02) 6545 1333	Scone Equine Hospital
AVA No: 80126	106 Liverpool St
VPB No: NSW 18641	Scone NSW 2337